



PRESENTING CLINICAL SIGNS

DATE History: Pre-breeding evaluation. No murmur.

7/26/22 **ECHOCARDIOGRAPHIC FINDINGS**
2D, M-mode, and Doppler study.

PERFORMED BY: Left atrial size is normal. The mitral valve is normal. Left ventricular wall thickness is normal. Left ventricular internal dimensions are normal. Left ventricular systolic function is normal. The aorta and aortic valve are normal. Right atrial and right ventricular dimensions are normal. The tricuspid valve is normal. The pulmonary artery and pulmonic valve are normal. No shunting lesions are visualized. No pericardial effusion or cardiac masses are seen.

Dr. Meredith Swart

INTERPRETED BY

Keith Blass, DVM,
MS, DACVIM
(Cardiology)

PATIENT

Hades Arguin

LA/Ao - 1.43
IVSd - 3.9 mm
LVPWd - 4.0 mm
LVIDd - 16.8 mm
LVIDs - 9.1 mm
FS - 45.8%
LVOT - 0.60 m/s

ASSESSMENT/RECOMMENDATIONS
Normal echocardiogram

SPECIES

Feline

This examination demonstrates no evidence of structural heart disease. As such, no contraindication to breeding Hades is appreciated in the image set. Having said that, it is possible that Hades could develop an acquired cardiomyopathy as he ages, therefore, yearly NT-proBNP levels and/or echocardiography should be considered to make sure that he remains free of disease.

BREED

Sphinx

No therapy is recommended based on this exam.

SEX

MI

AGE

9 mo

WEIGHT

9.6 lb



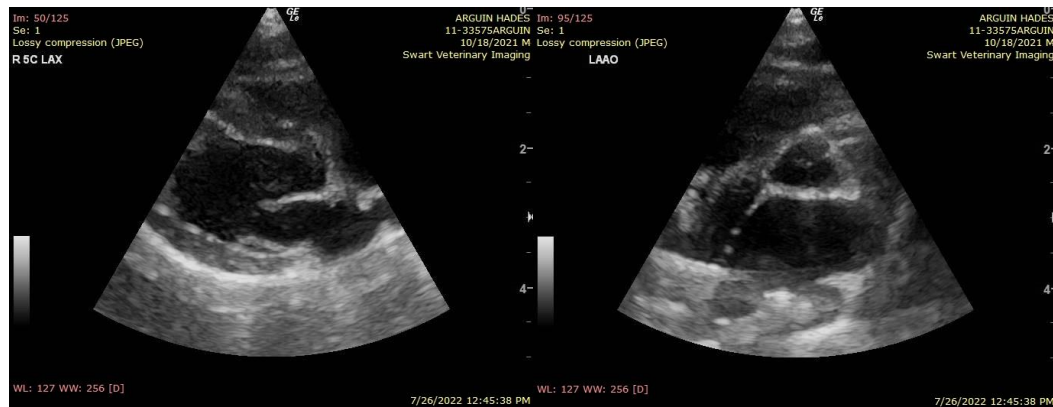

HOSPITAL NAME

Swart Veterinary
Imaging

The information and recommendations provided are based on the images presented by the referring veterinarian. No evaluation can be communicated regarding pathology that was not visible in the image/video clips provided.

Thank you for this referral. If the clinical or image interpretation does not parallel your findings or if I can be of any further assistance please contact me.

REFERRING VET

Dr. Swart



DATE Keith Blass, DVM, MS, DACVIM (Cardiology)
KeithBlass@gmail.com
631-804-5754

7/26/22

PERFORMED BY:

Dr. Meredith Swart

INTERPRETED BY

Keith Blass, DVM,
MS, DACVIM
(Cardiology)

PATIENT

Hades Arguin

SPECIES

Feline

BREED

Sphinx

SEX

MI

AGE

9 mo

WEIGHT

9.6 lb

HOSPITAL NAME

Swart Veterinary
Imaging

REFERRING VET

Dr. Swart